ANATOMY – THORAX

Label the following diagrams.



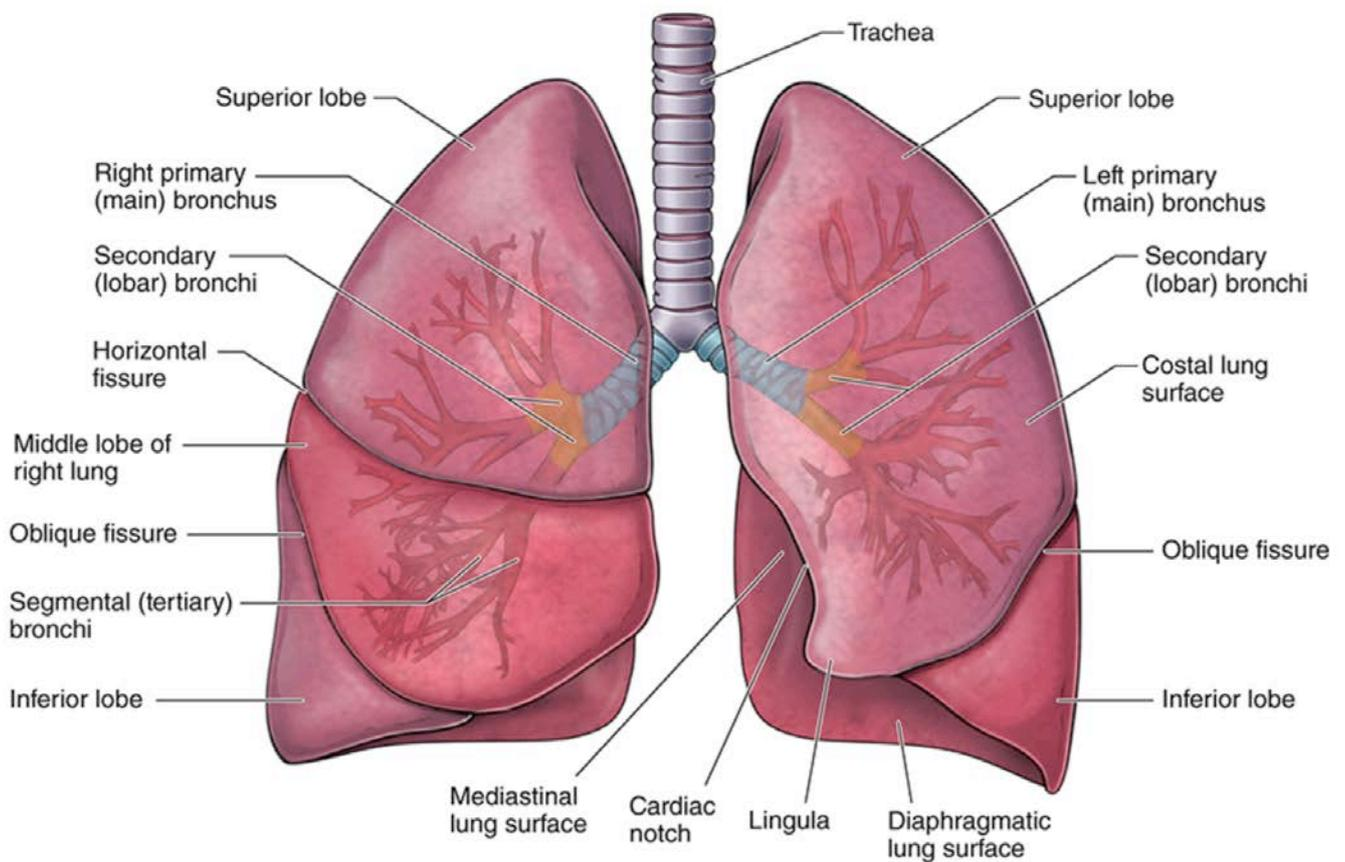

Structures of the superior and posterior mediastinum.

