## ANATOMY – anteromedial thigh

Label the following diagram of the femoral triangle.



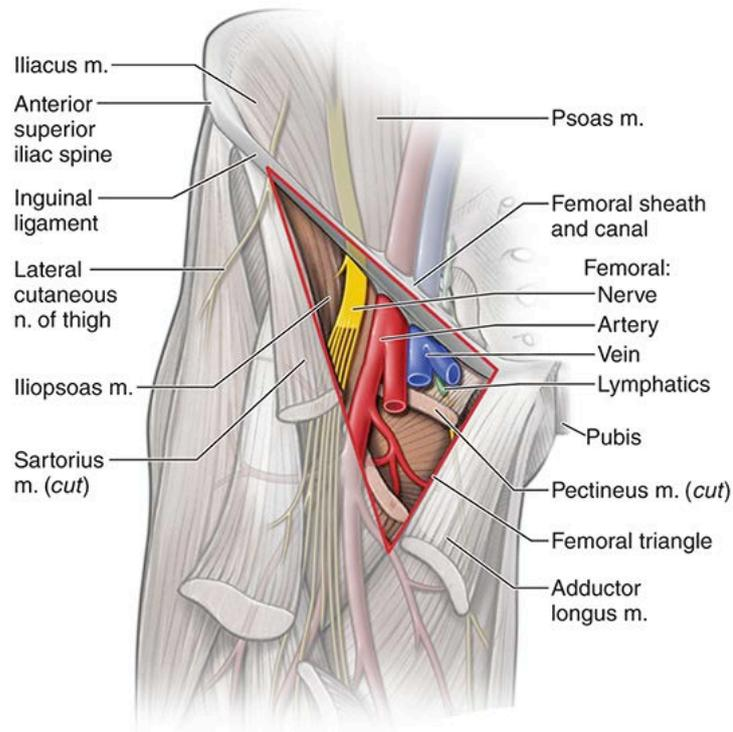

Label the following diagram of the lumbar plexus.



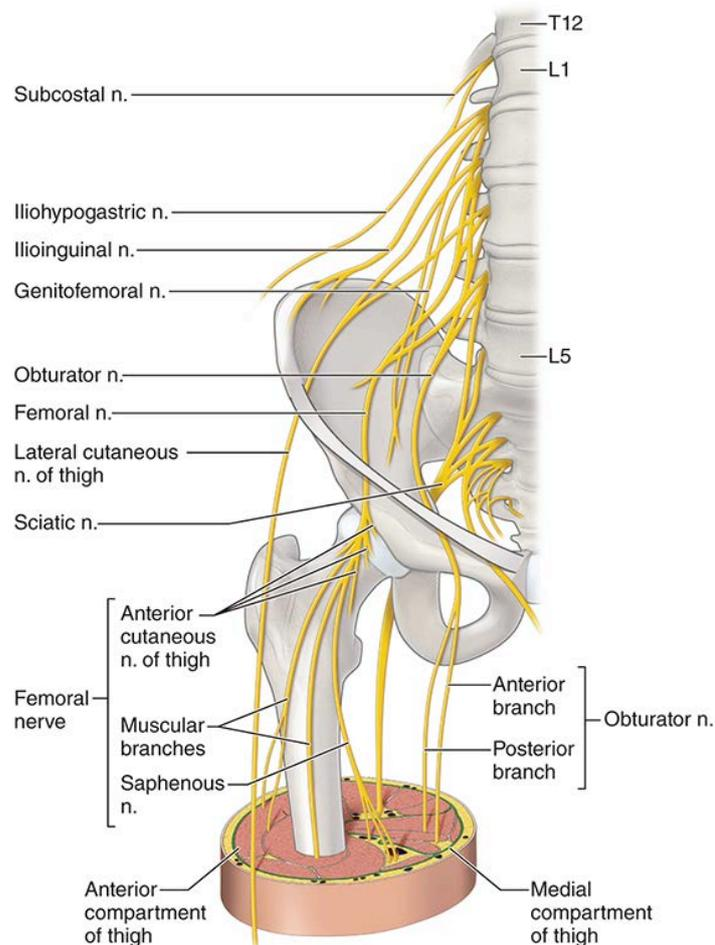

Label the following diagram of the anterior muscles of the thigh.



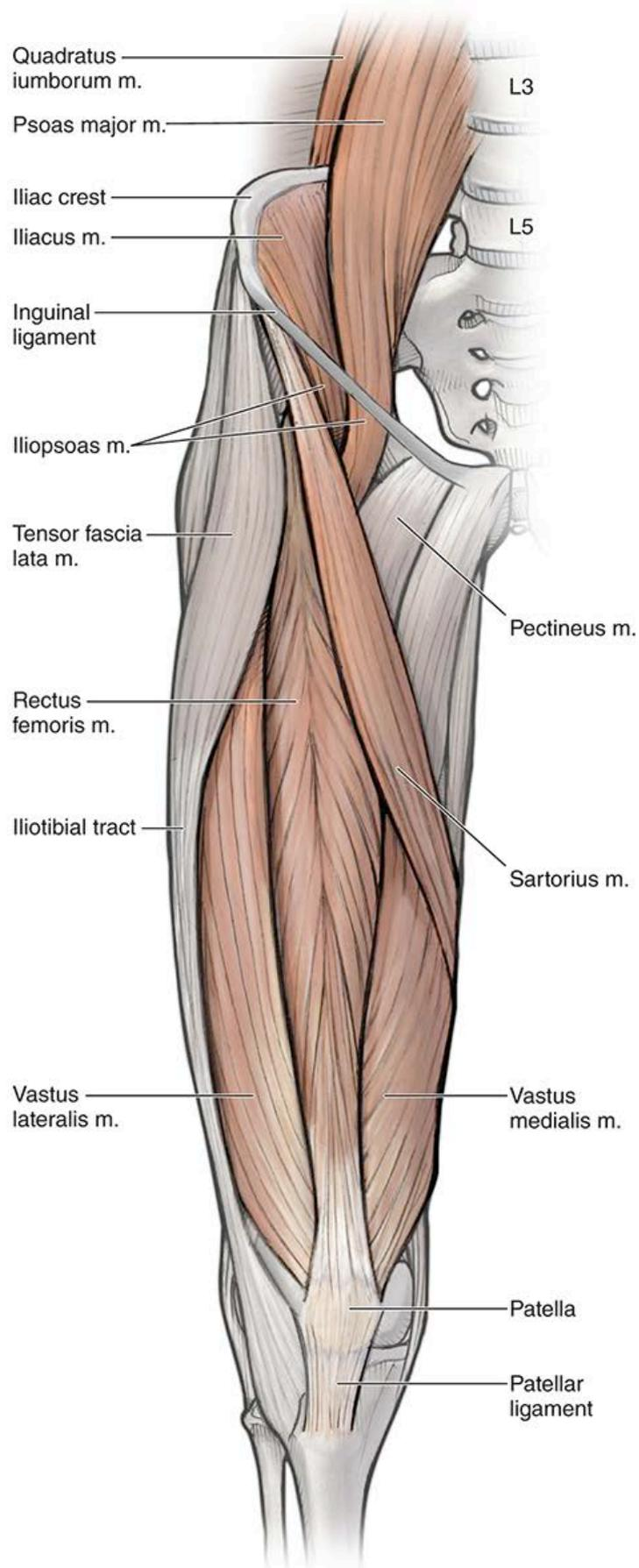

Label the following diagram of the medial thigh muscles.

