ANATOMY – Bones and Joints of the Lower Limb

Label the following



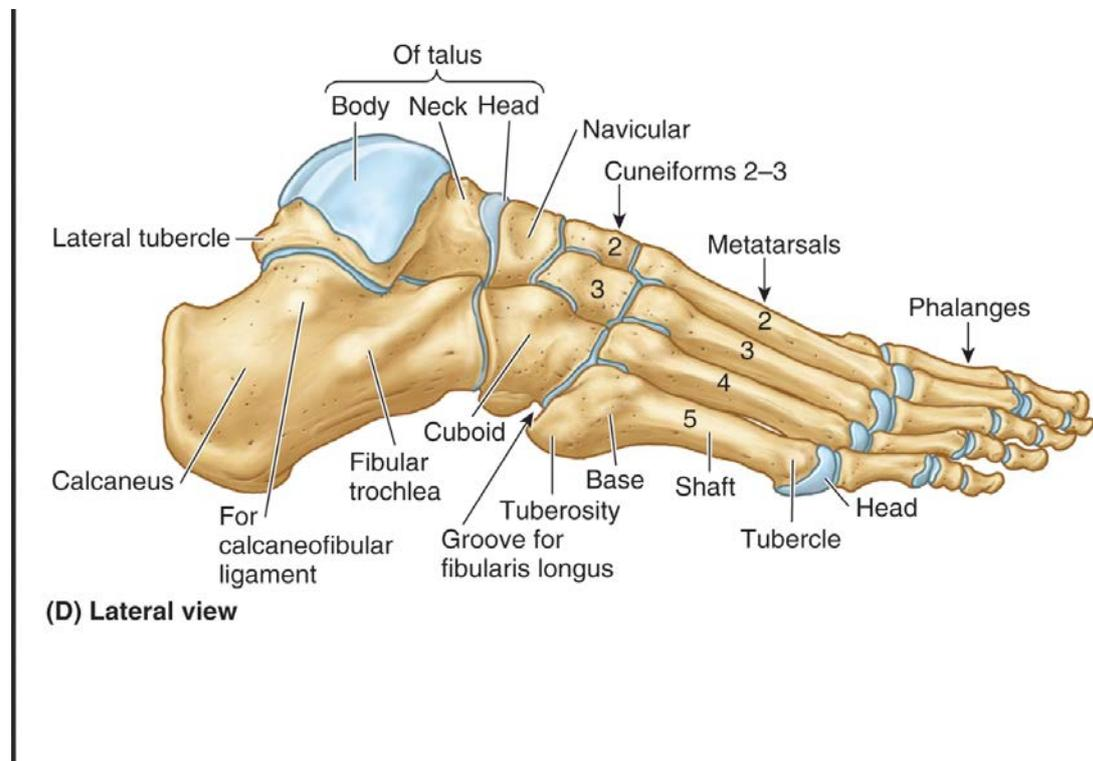

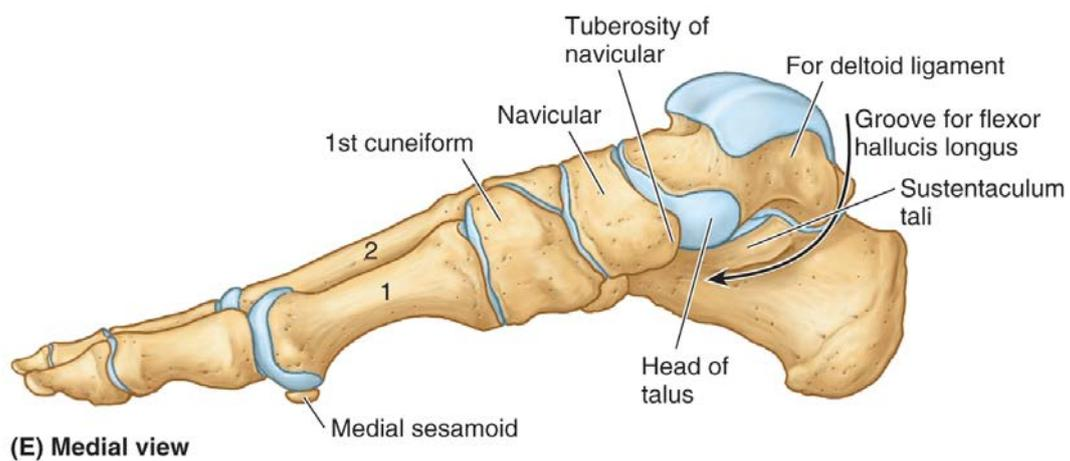

Joints
 - - - Tarsometatarsal
 - - - Transverse tarsal



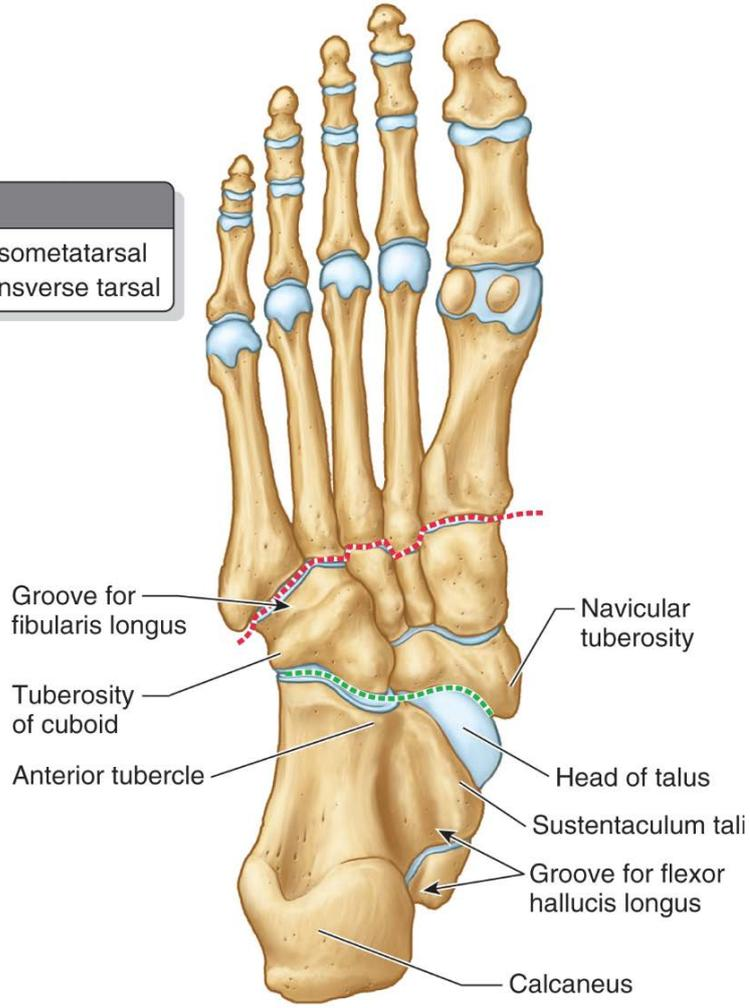

(B) Inferior view of plantar aspect



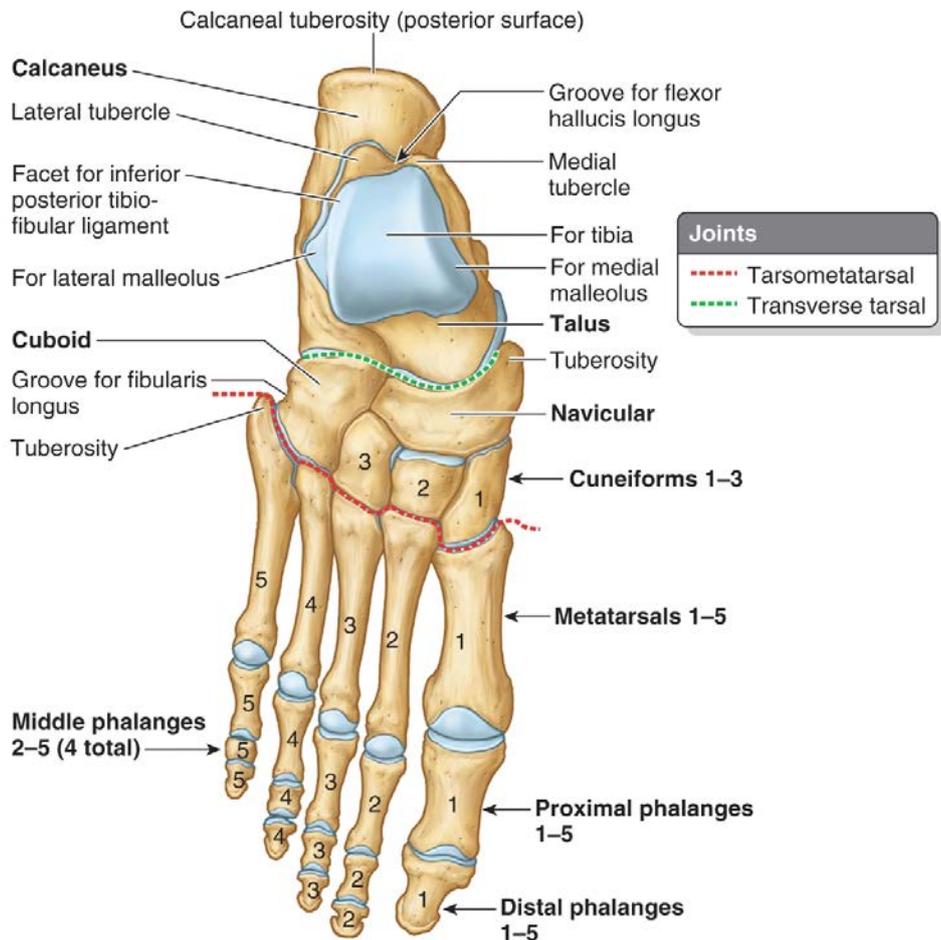

(A) Superior view of dorsum of foot



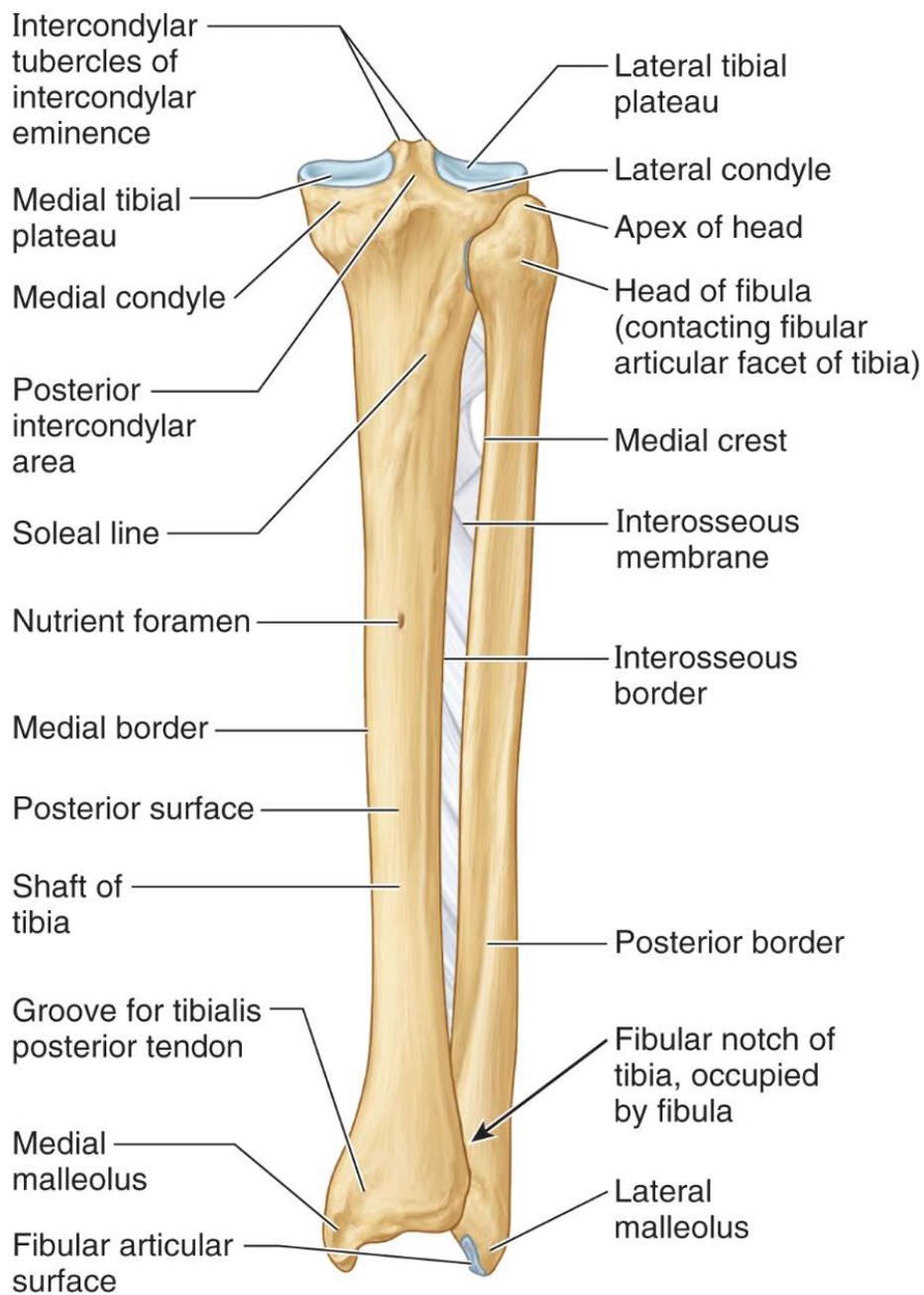

Posterior view (right side)



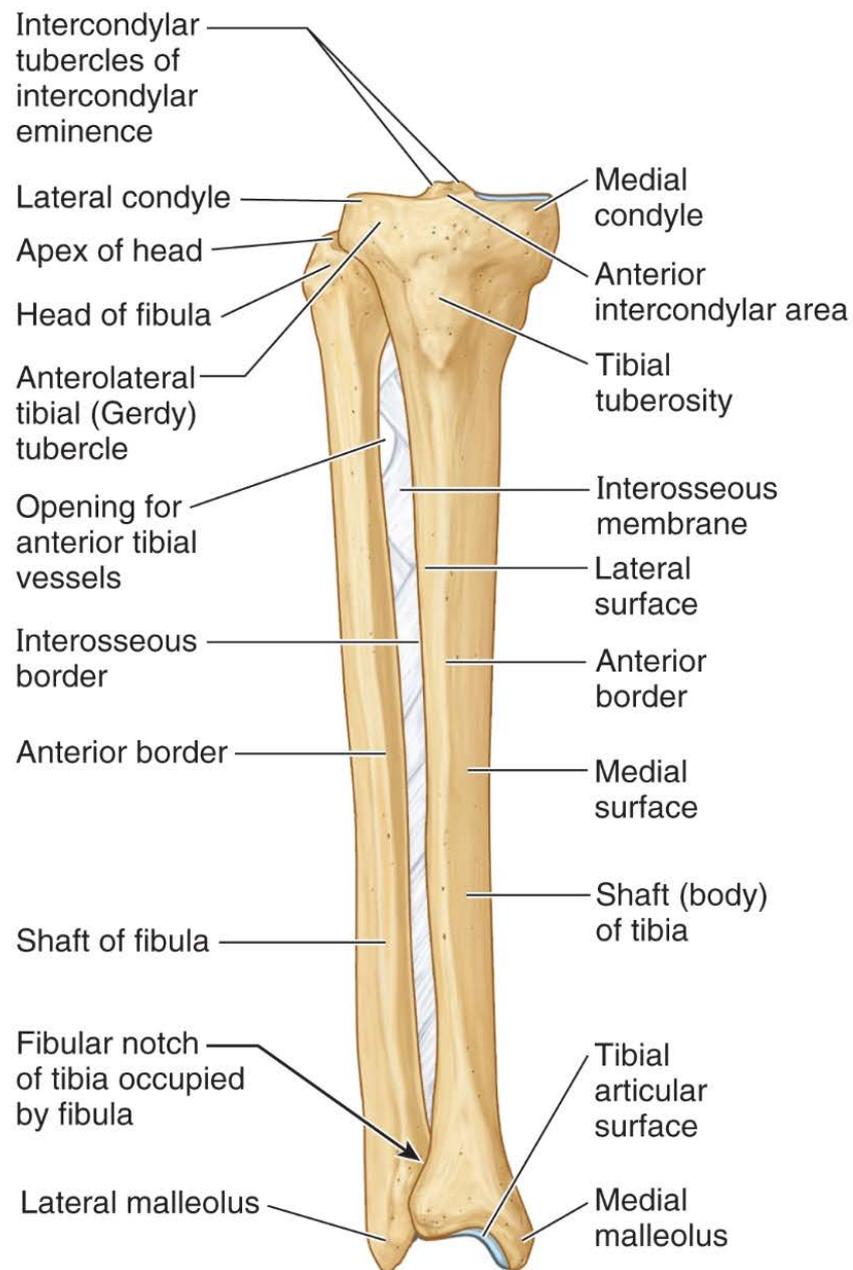

Anterior view (right side)



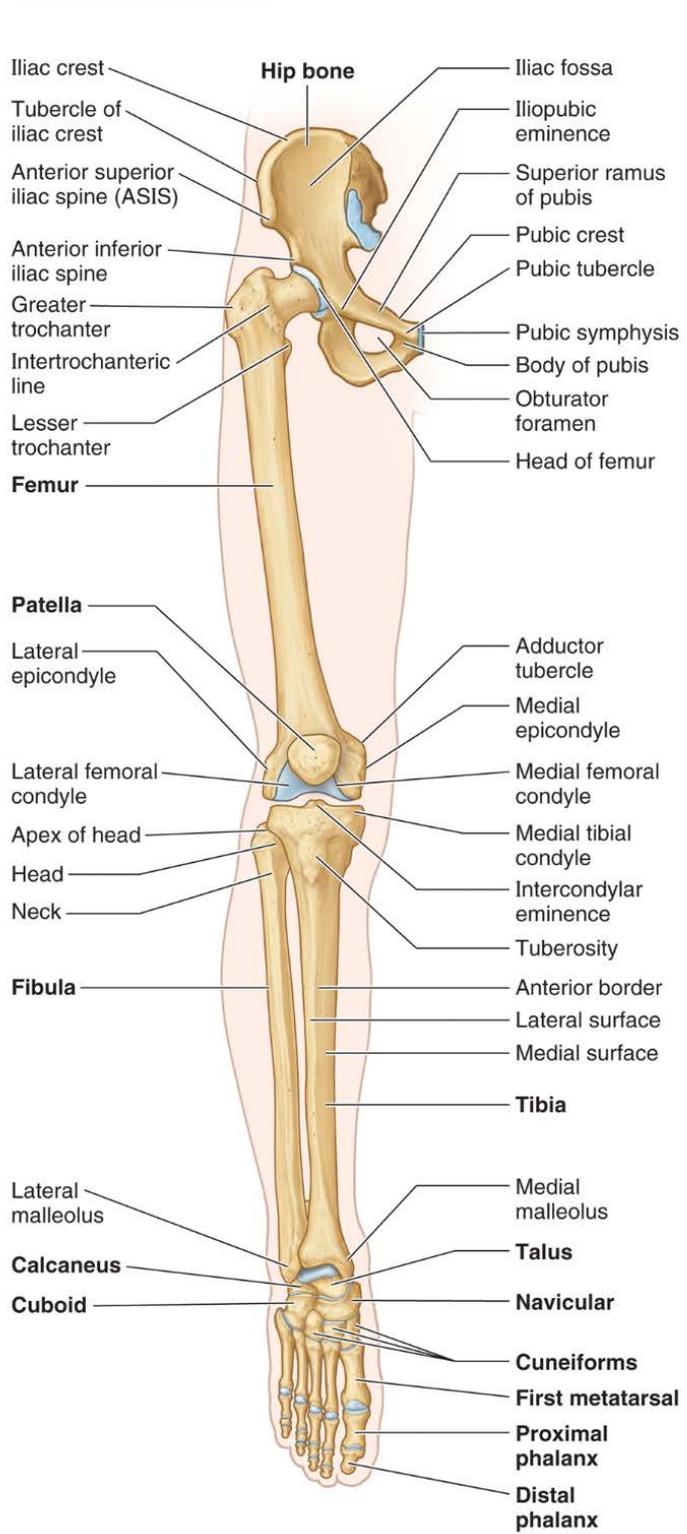

(A) Anterior view



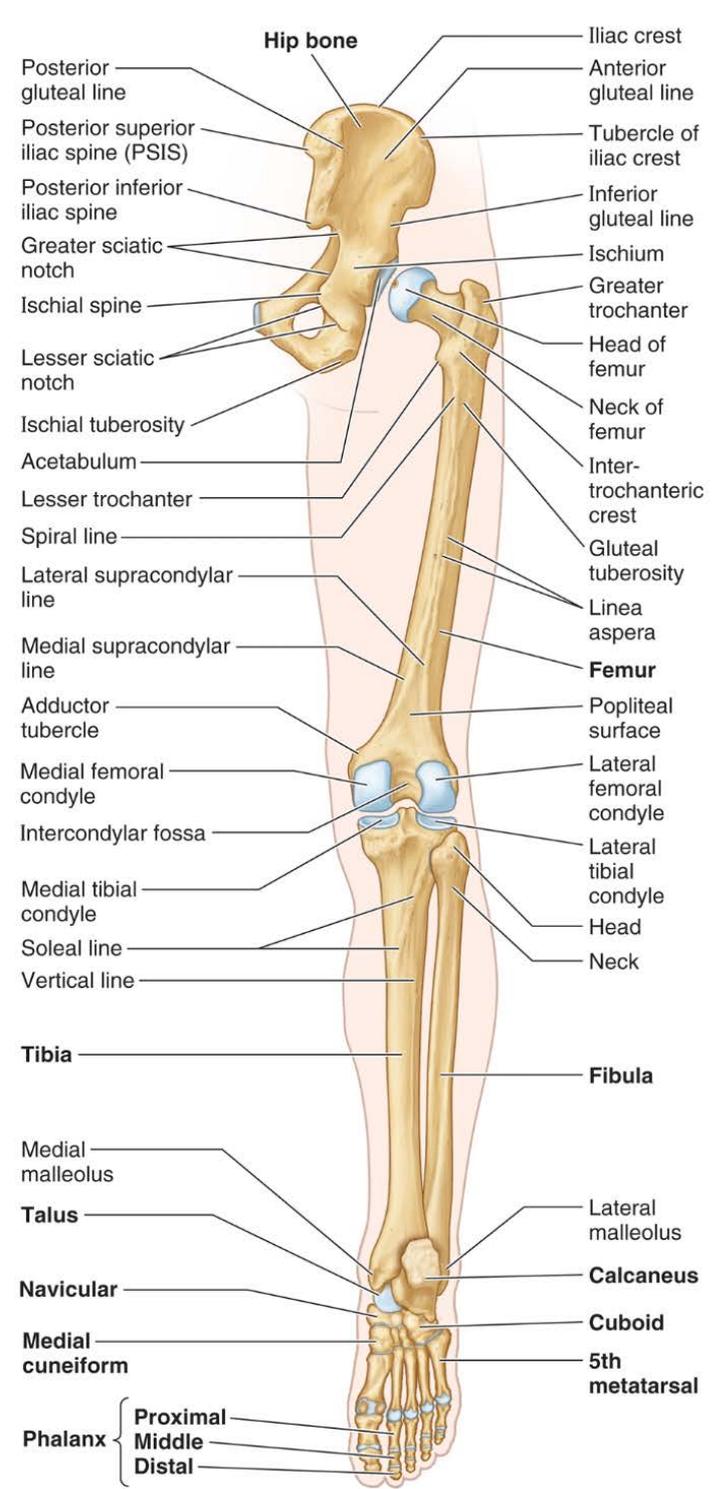

(B) Posterior view